Tibia & Fibula Bones

MassageNerd.com



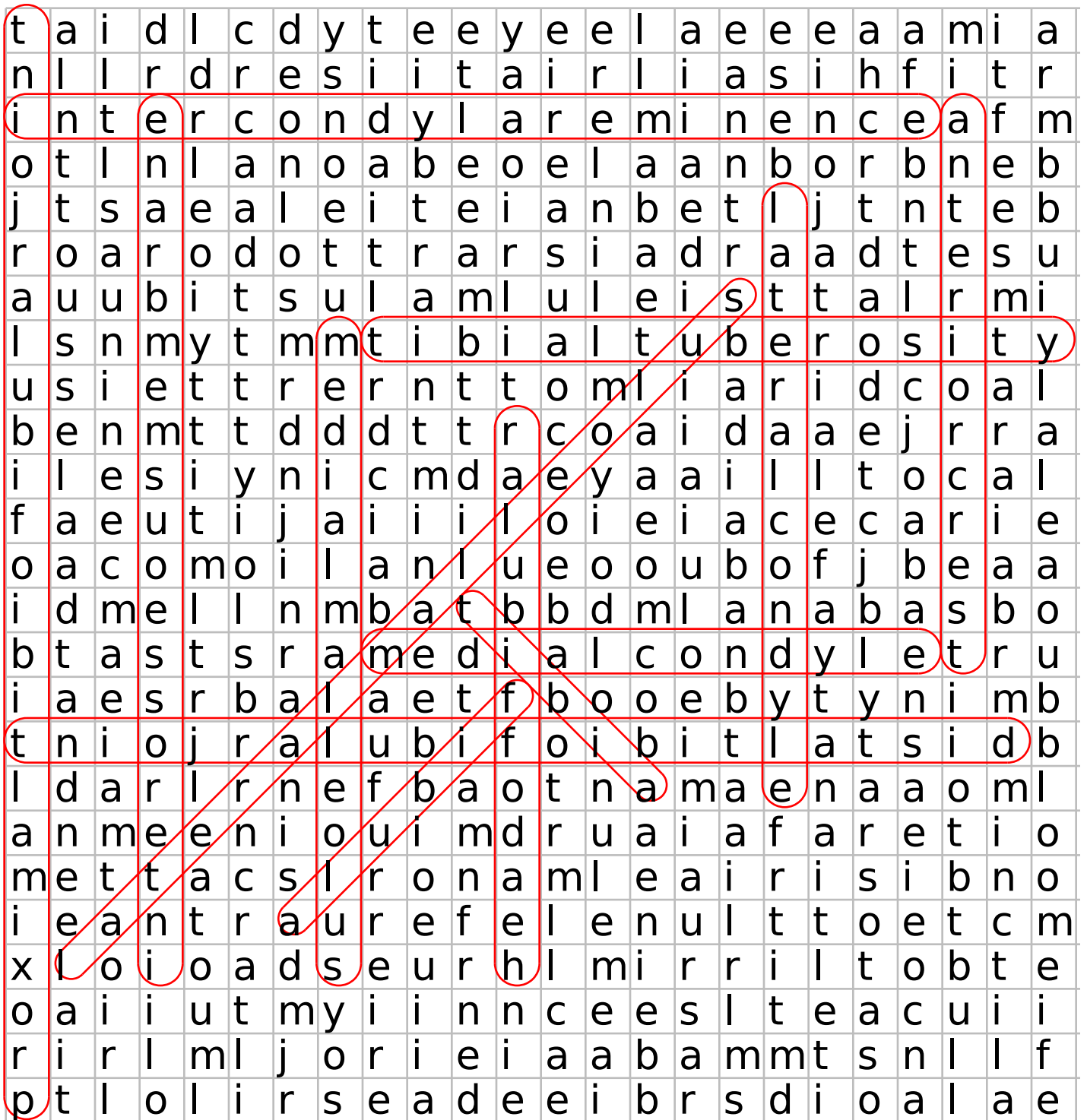

Anterior Crest
 Head of Fibular
 Lateral Condyle
 Medial Malleolus
 Tibial Tuberosity

Distal Tibiofibular Joint
 Intercondylar Eminence
 Lateral Malleolus
 Proximal Tibiofibular Joint

Fibula
 Interosseous Membrane
 Medial Condyle
 Tibia