Humerus Bone

MassageNerd.com



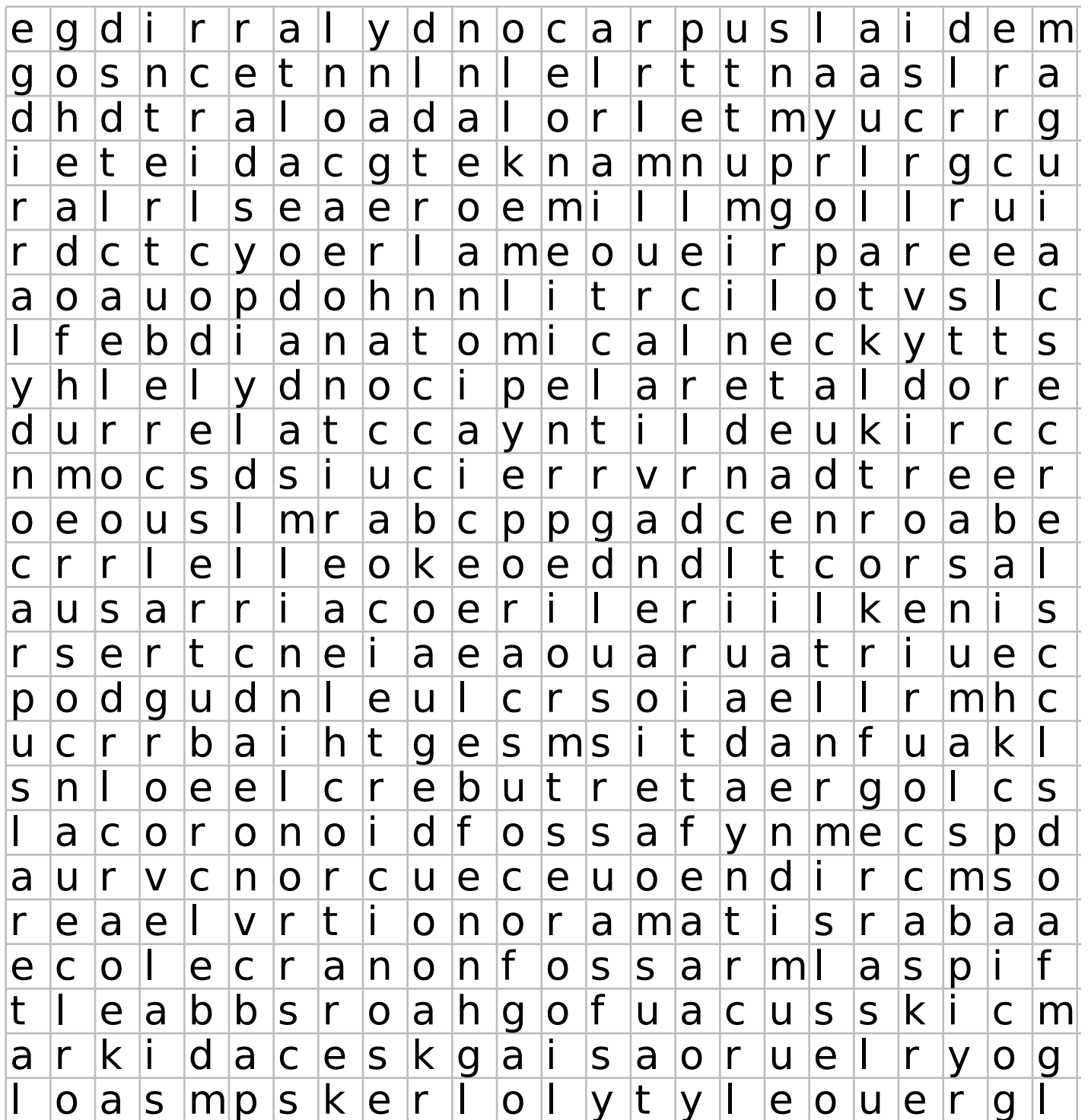

Anatomical Neck
 Coronoid Fossa
 Head of Humerus
 Lateral supracondylar Ridge
 Medial supracondylar Ridge
 Radial Groove

Anatomical Neck
 Deltoid Tuberosity
 Intertubercular Groove
 Lesser Tubercle
 Olecranon Fossa
 Surgical Neck

Capitulum
 Greater Tubercle
 Lateral Epicondyle
 Medial Epicondyle
 Radial Fossa
 Trochlea